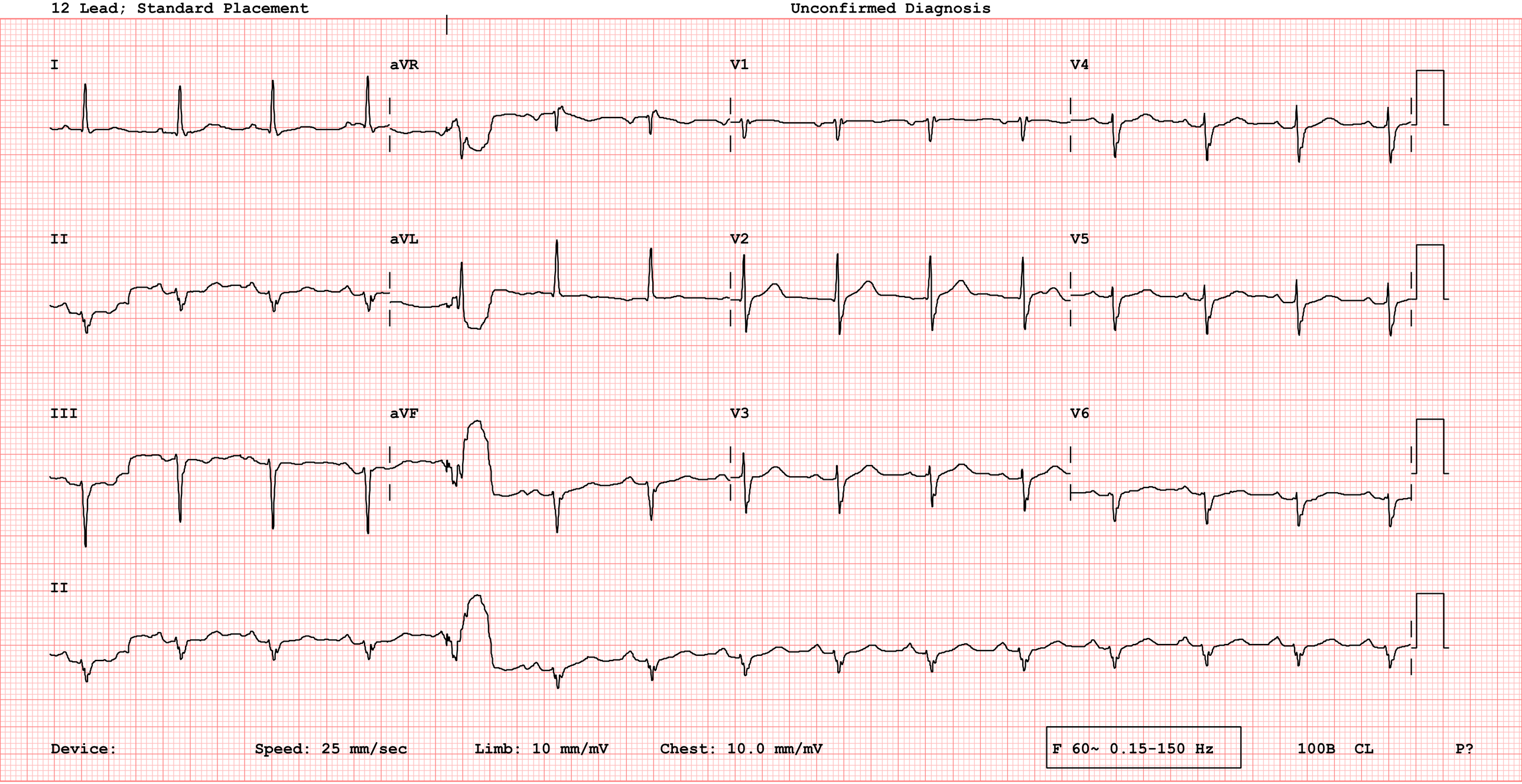
VIJAYAGIRI ESHWARAIAH 17/08/2022 15:00:11

72 Years Male SRINIVASA HEART CENTRE,HNK,WGL.

Rate	88	. SINUS RHYTHM	normal P axis, V-rate 50- 99
RR	682	. BORDERLINE IVCD WITH LAD	QRSd >112mS, axis(-90,-30)
PR	168	. ABNORMAL R-WAVE PROGRESSION, LATE TRANSITION	QRS area<0 in V5/V6
QRSD	112	. INFERIOR INFARCT, OLD	Q >35mS, II III aVF
QT	370	. BASELINE WANDER IN LEAD(S) V6	
QTcB	448		
QTcF	420		
--AXIS--			
P	55		
QRS	-58		
T	44		

- ABNORMAL ECG -

12 Lead; Standard Placement Unconfirmed Diagnosis



Device: Speed: 25 mm/sec Limb: 10 mm/mV Chest: 10.0 mm/mV F 60~ 0.15-150 Hz 100B CL P?